<u>John Dunn, MD</u>

Double Board-Certified Hand, Wrist, and Nerve Surgeon

JohnDunnMD.com

SCAPHOID FRACTURE



What is it?

- The Scaphoid bone is covered in cartilage and is shaped like a boat or twisted peanut.
- While it is the most important bone in the wrist it also has the worst blood supply and is always at risk for both fracture and for not healing after fracturing.
 - The blood supply to the proximal pole of the bone is very poor.
- Many important ligaments attach to the Scaphoid.

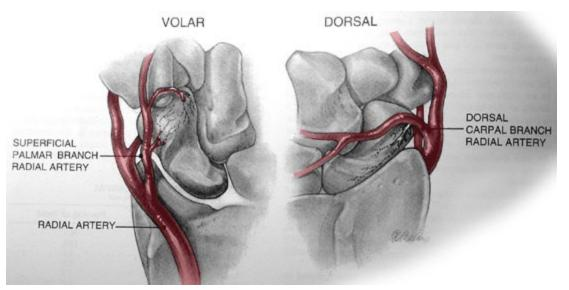

Who gets it?

- 15% of all wrist injuries.
- Most common among men in their 20-30s after a fall onto an outstretched wrist in contact sports.
 - Many patients may think the injury is a sprain and the fracture can go un-diagnosed for years.
 - If the fracture is not treated, the scaphoid may lose blood supply and painful arthritis will develop.

What can you do about it?

- No MRI/CT is needed in *most* cases. X-Rays are required.
 - For fractures which are not initially evident, sometimes a MRI or CT will be ordered which will help the surgeon see subtle fractures.
- Depending on the patient's age, bone quality, activity level, type of fracture, chronicity of fracture, presence of arthritis, and preference for surgery, fractures may be treated with:
 - Short arm cast.
 - Surgery with a single screw.
 - Depending on the location of the fracture the incision may be on the palm or on the back (dorsum) of the wrist.

John Dunn, MD Double Board-Certified Hand, Wrist, and Nerve Surgeon JohnDunnMD.com



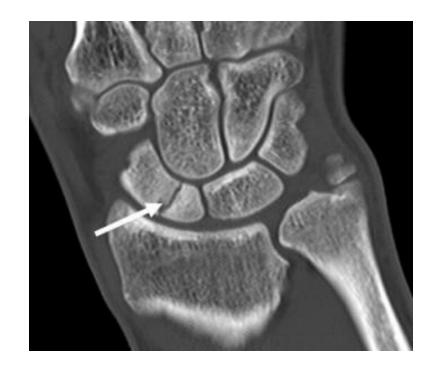

Surgery:

- The surgery involves a 4 cm incision over the scaphoid bone.
 - A single screw is placed in the middle of the bone holding the two ends together.
 - Sometimes bone graft is used from your distal radius.
 - Rarely, bone morphogenetic protein may be used to help stimulate healing.

Post-operative course:

- Pain pills may be needed for the first 5-7 days.
- Black nylon sutures are removed at the first post-operative visit in 2 weeks.
 - This suture is inert (does not react with your body) and is sturdy.
 - The wrist is immobilized with a splint until sutures are removed.
 - Depending on the fracture you will likely be put into a short arm cast for an additional 4 weeks at this point.
- You can text, type, and do light duties with the hand in the splint (but no weight bearing)
- Therapy may be helpful especially early when the cast is removed.
- The second post-operative visit is at 6 weeks after surgery.
- Often a CT scan is obtained at 3 months to make sure there is healing.
 - \circ If there is healing, therapy may be advanced to weight bearing.

<u>John Dunn, MD</u>

Double Board-Certified Hand, Wrist, and Nerve Surgeon

JohnDunnMD.com

- If the fracture had poor healing characteristics, the CT scan may be moved back to 4 or 5 months.
- \circ ~ To help healing for certain cases, a bone stimulator may be used.

Outcomes

- Benefits of surgery:
 - Earlier time to fracture healing.
 - Anatomic reduction of fracture restores native anatomy.
 - Quicker return to heavy labor.
- Grip strength (95%), healing (95%), full motion, and return to labor at 8 weeks.

Complications

- Risk damage to neurovascular structures, infection, tendon injury (extensor), wound complications, and need for revision surgery, and arthritis.
 - Osteonecrosis is a particular concern when there is a proximal pole fracture.
 - Non-healing fracture in 5-10% of scaphoid fractures.

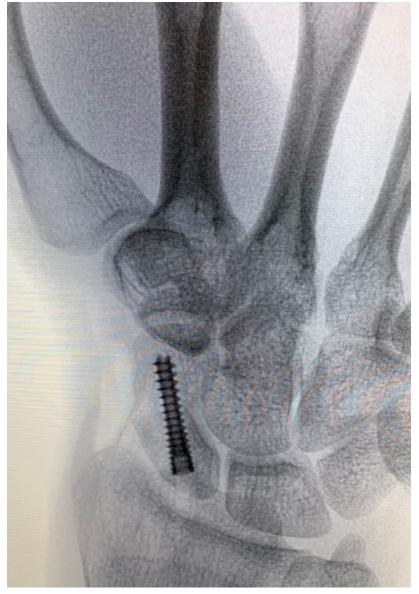

<u>John Dunn, MD</u>

Double Board-Certified Hand, Wrist, and Nerve Surgeon

JohnDunnMD.com

